

FIG. 1A

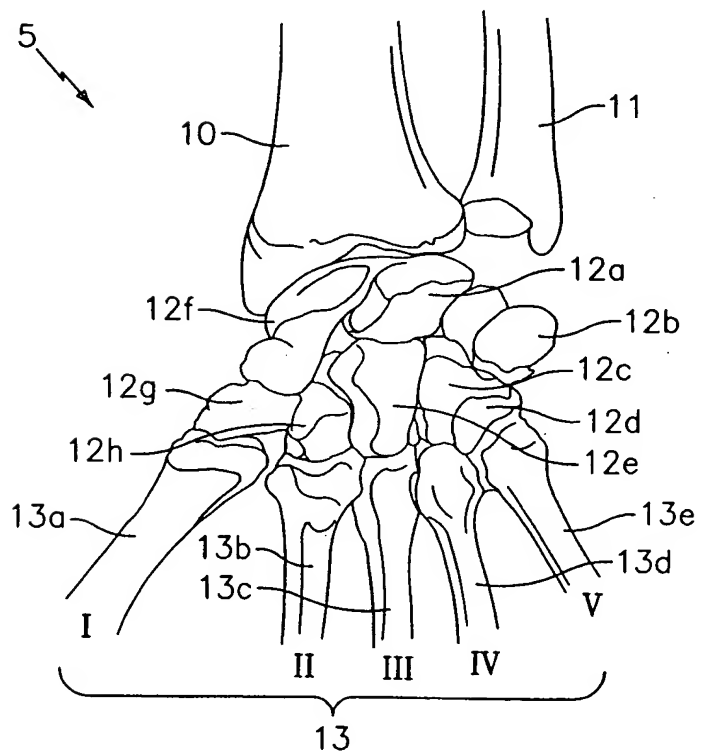

FIG. 1B

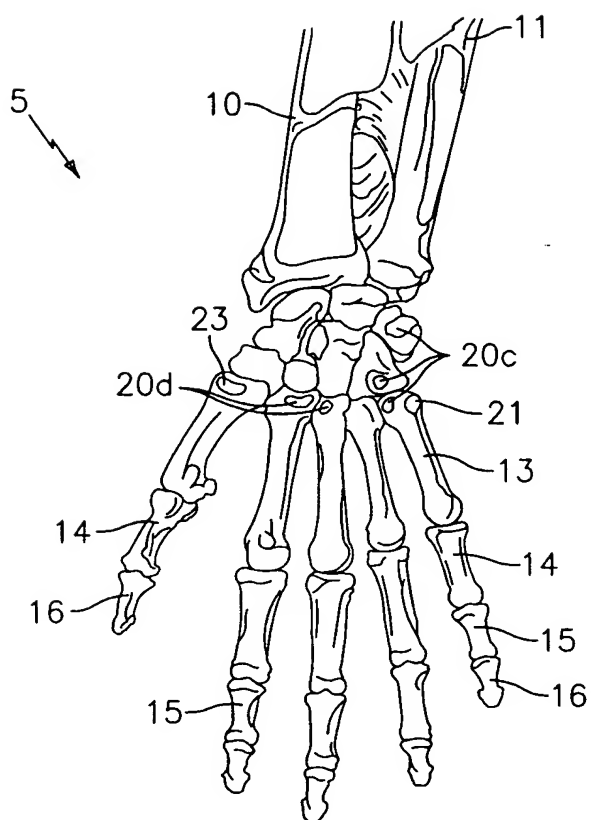

FIG. 2

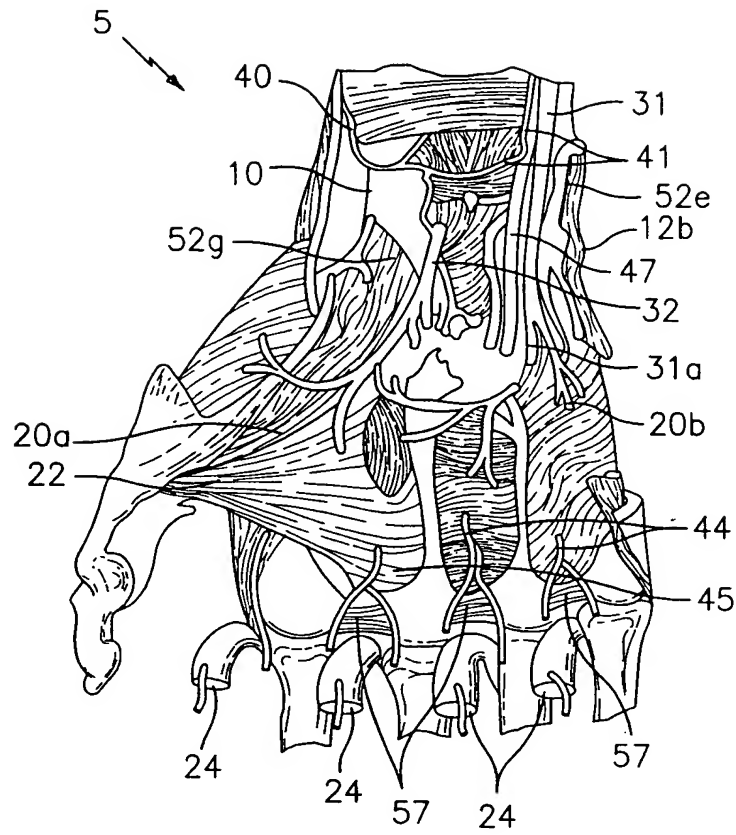

FIG. 3

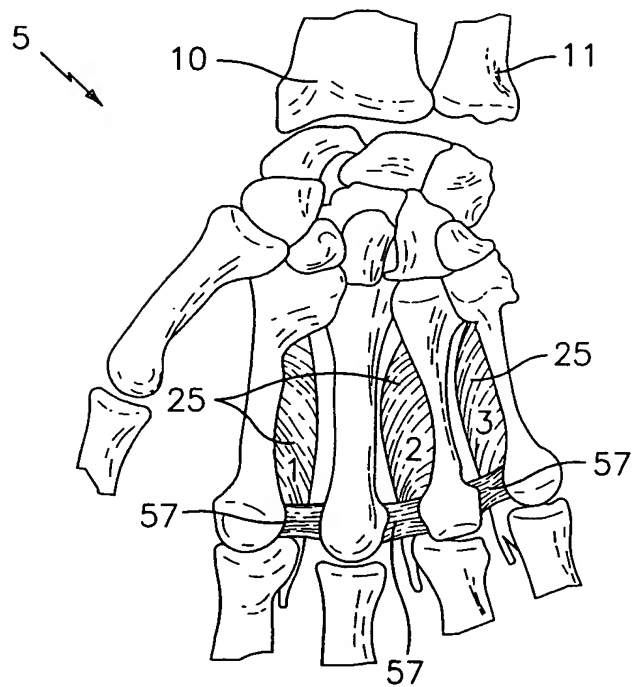

FIG. 4

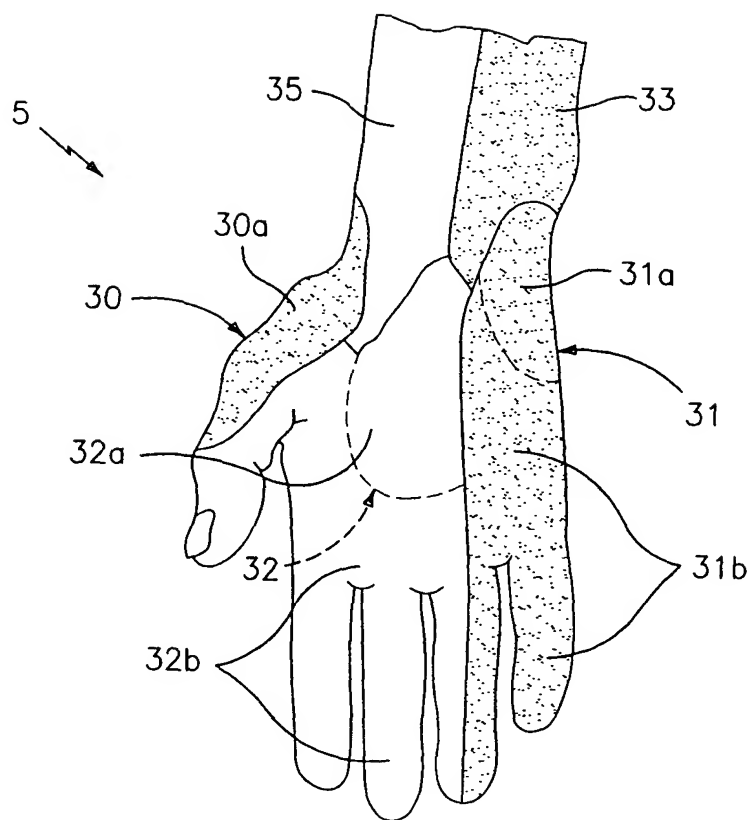

FIG. 5A

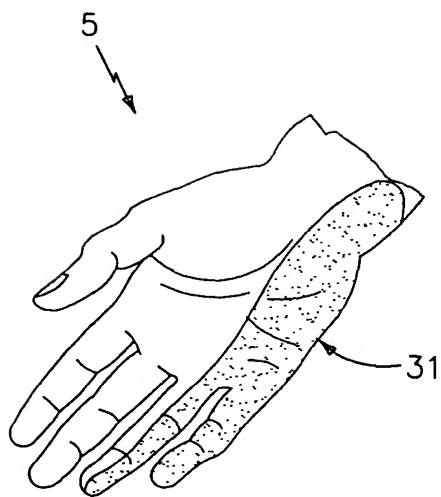

FIG. 5B

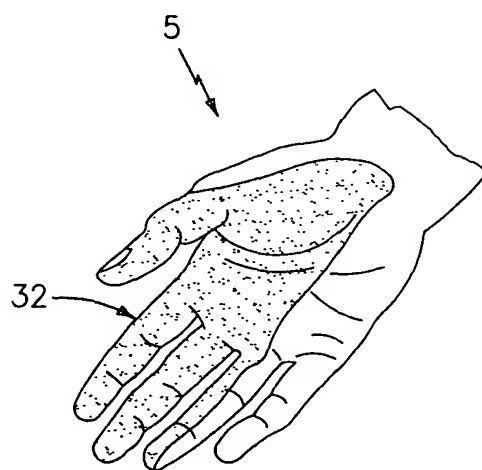

FIG. 5C

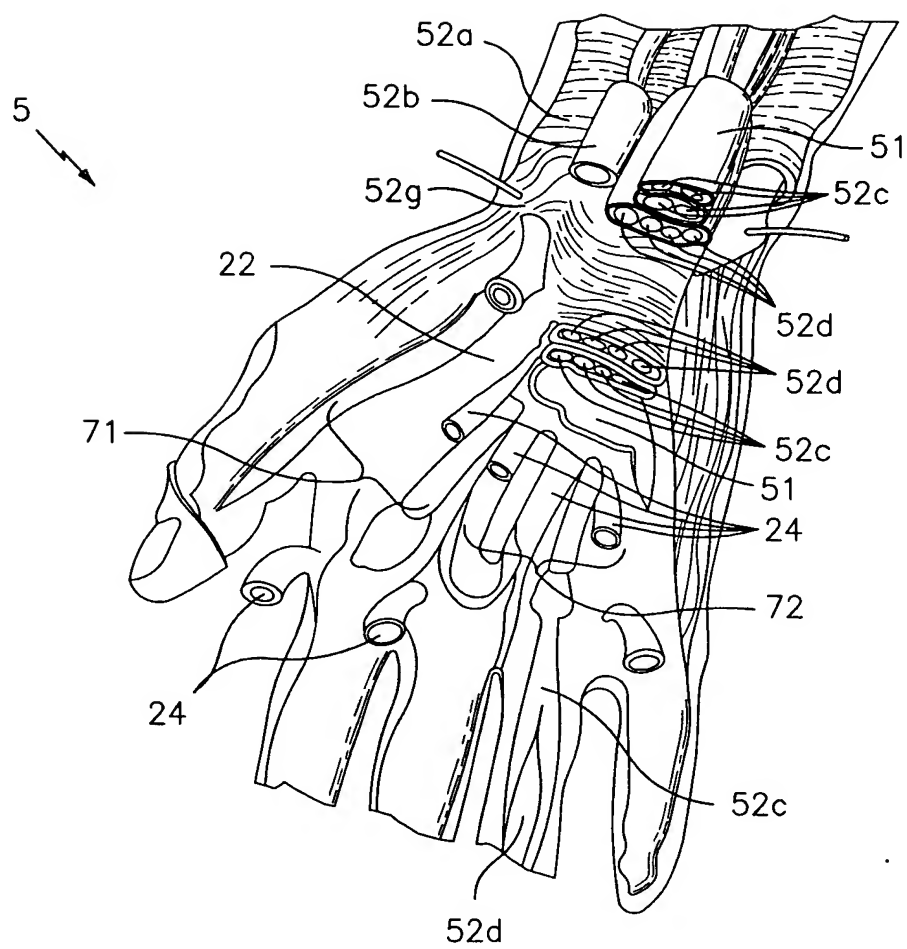

**FIG. 6**

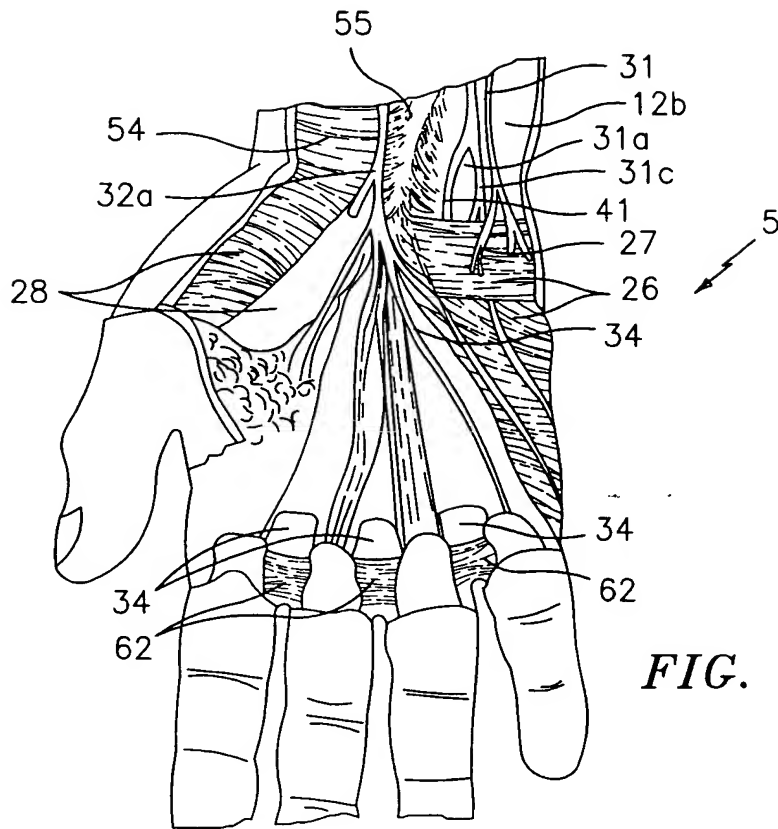

FIG. 7A

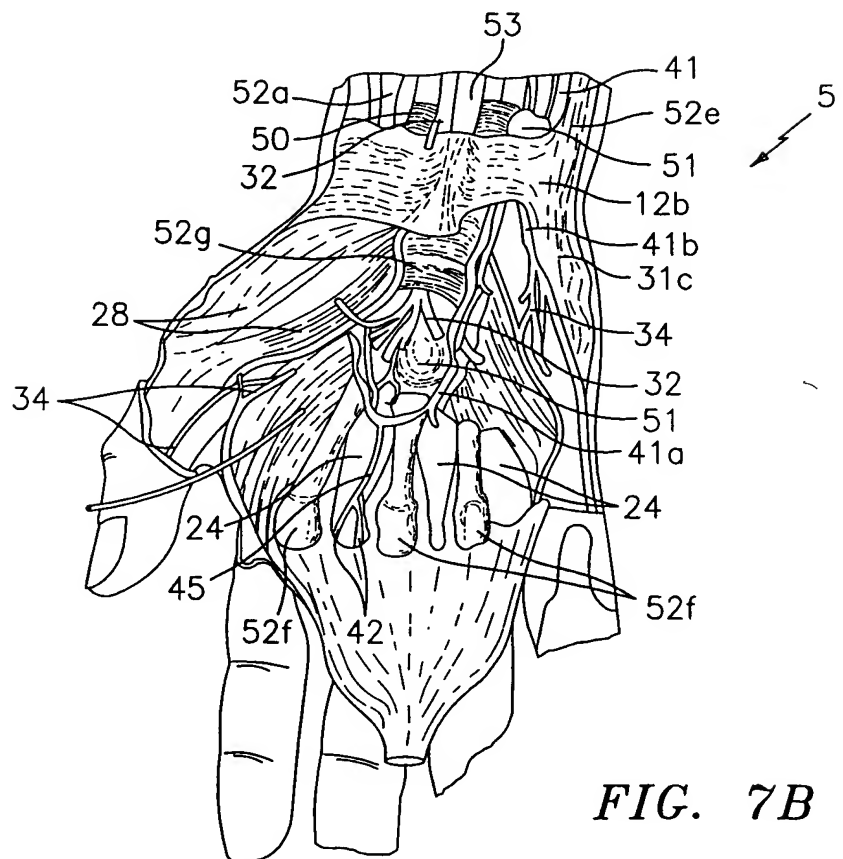

FIG. 7B

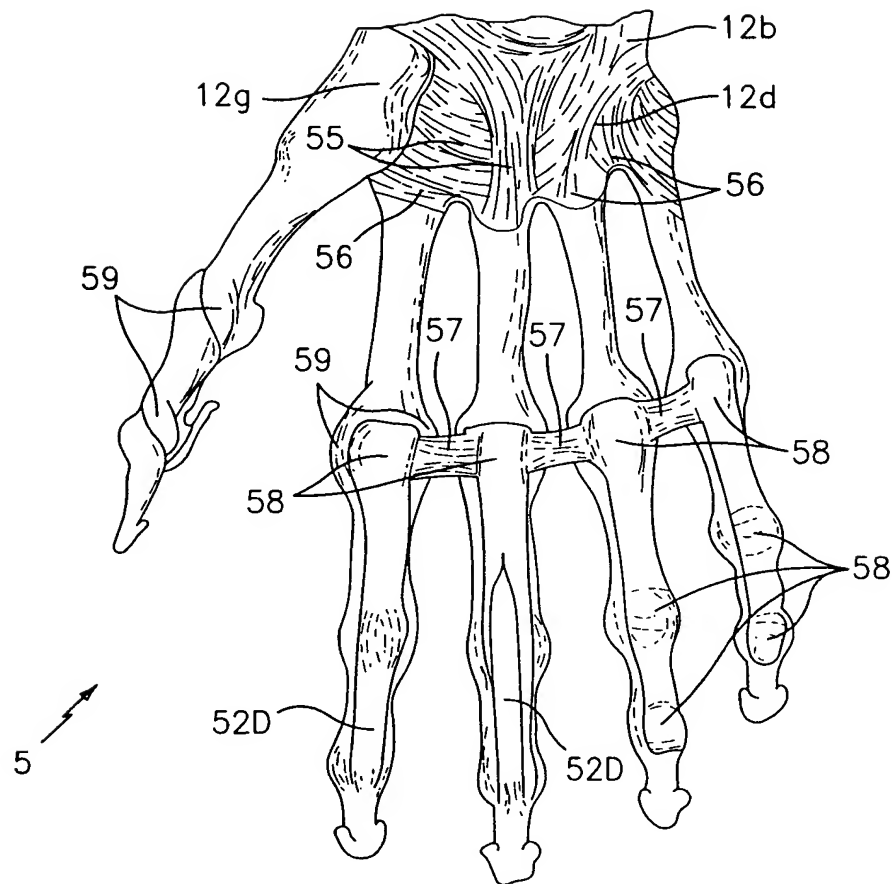

*FIG. 8*

FIG. 9B

9/26

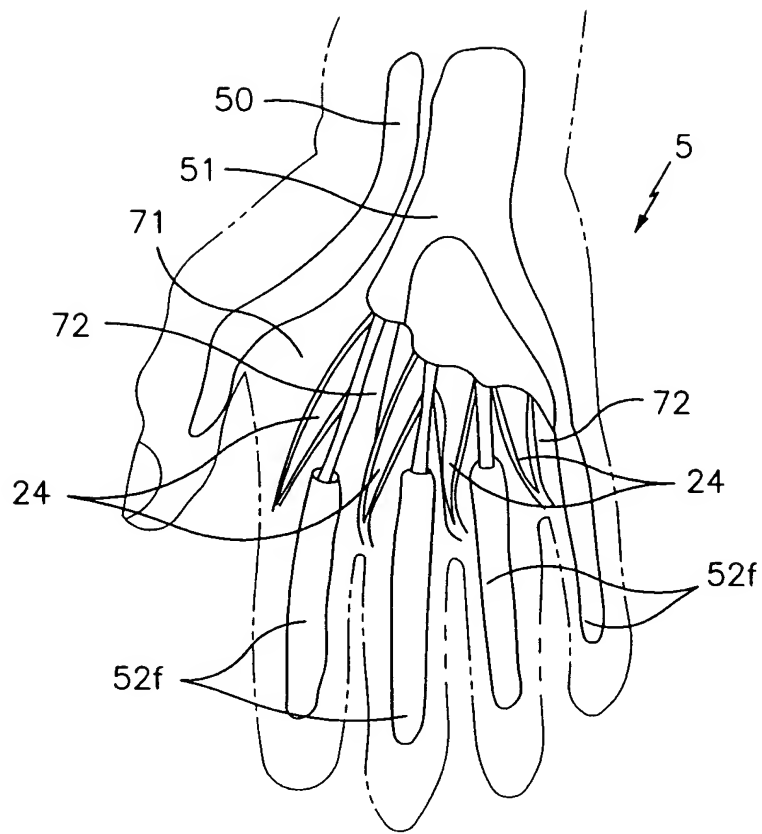

FIG. 10

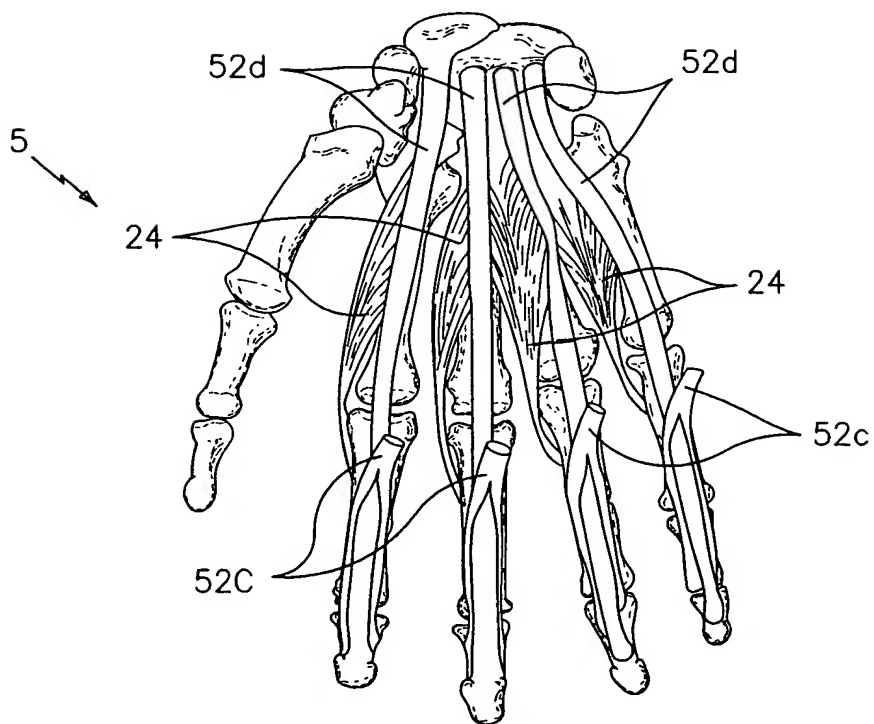

FIG. 11

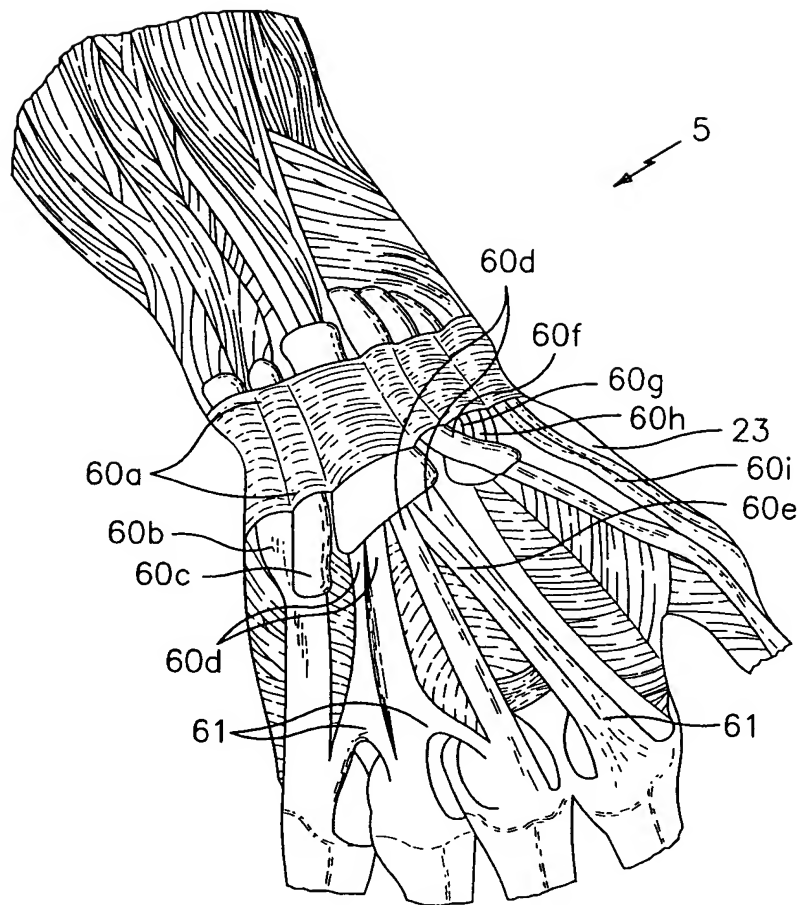

FIG. 12

Hand Reference Chart

General Name	Specific Name (if applicable)	Ref. No.
<i>Bones of the Hand</i>		
		5
Radius		10
Ulna		11
Carpal Bones		12
	lunate bone	12a
	pisiform bone	12b
	hamate bone	12c
	hamulus of the hamate bone	12d
	capitate bone	12e
	scaphoid bone	12f
	trapezium bone	12g
	trapezoid bone	12f
Metacarpal Bones		13
	I	13a
	II	13b
	III	13c
	IV	13d
	V	13e
Proximal Phalanges		14
Middle Phalanges		15
Distal Phalanges		16
<i>Muscles of the Hand</i>		
Flexor		20
	pollicis brevis	20a
	digiti minimi brevis	20b
	carpi ulnaris	20c
	carpi radialis	20d
Extensor carpi ulnaris		21
Adductor pollicis		22
Abductor pollicis longus		23
Lumbrical Muscles		24
Palmar interosseous muscles		25
Hypothenar		26
Palmaris brevis		27

FIG. 13A

Hand Reference Chart

General Name	Specific Name (if applicable)	Ref. No.
Thenar		28
Abductor pollicis brevis		29
<i>Nerves of the Hand</i>		
Radial Nerve		30
	superficial branch	30a
Ulnar Nerve		31
	palmar branch	31a
	palmar digital branches	31b
	superficial branch	31c
Median Nerve		32
	palmar branch	32a
	palmar digital branches	32b
Medial antebranchial cutaneous		33
Palmar digital nerves		34
Musculocutaneous Nerve		35
<i>Arteries and Veins of the Hand</i>		
Radial Artery		40
	superficial palmar branch	40a
Ulnar Artery		41
	superficial palmar arterial arch	41a
	palmar branches	41b
Palmar digital arteries		42
Radialis indicis artery		43
Palmar metacarpal arteries		44
Common palmar digital arteries		45
Palmar carpal branches of radial and ulnar arteries		46
Palmar carpal arch		47

FIG. 13B

Hand Reference Chart

General Name	Specific Name (if applicable)	Ref. No.
<i>Tendons and Ligaments</i>		
Radial Bursa		50
Ulnar Bursa		51
Flexor		52
	Flexor carpi radialis tendon	52a
	Flexor pollicis longus	52b
	Flexor digitorum superficialis tendons	52c
	Flexor digitorum profundus tendons	52d
	Flexor carpi ulnaris tendon	52e
	Synovial Flexor tendon sheaths	52f
	retinaculum	52g
Palmaris longus tendon		53
Palmar carpal ligament		54
Palmar carpometacarpal ligaments		55
Palmar metacarpal ligaments		56
Deep transverse metacarpal ligaments		57
Palmar ligaments		58
Collateral ligaments		59
Extensor		60
	retinaculum	60a
	carpi ulnaris	60b
	digiti minimi	60c
	digitorum	60d
	indicis	60e
	pollicis longus	60f
	carpi radialis brevis	60g
	carpi radialis longus	60h
	pollicis brevis	60i
Intertendinous connections		61
Superficial metacarpal ligaments		62

FIG. 13C

Hand Reference Chart

General Name	Specific Name (if applicable)	Ref. No.
<i>General Hand Features</i>		
Distal Limit of Palmar Arch		70
Thenar Space		71
Midpalmar Space		72

FIG. 13D

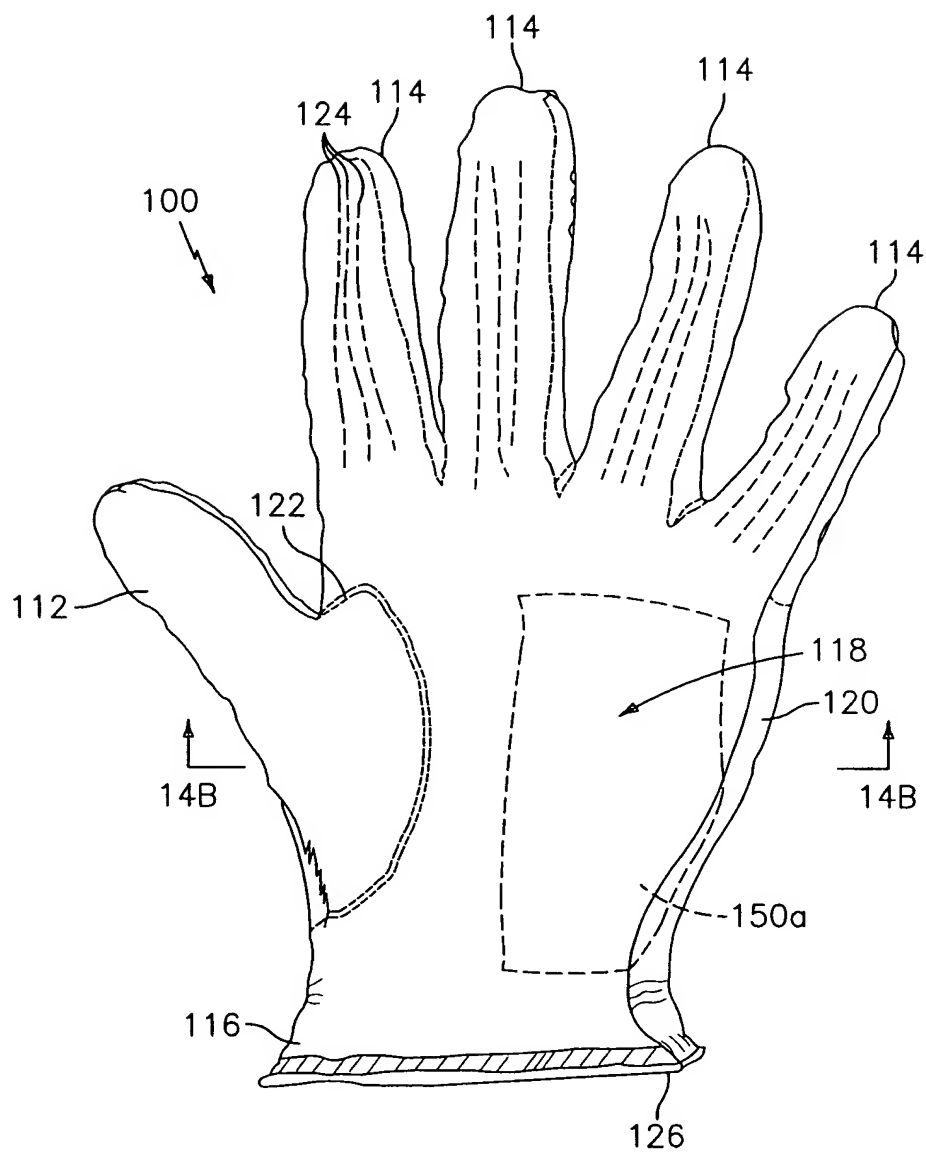

**FIG. 14A**

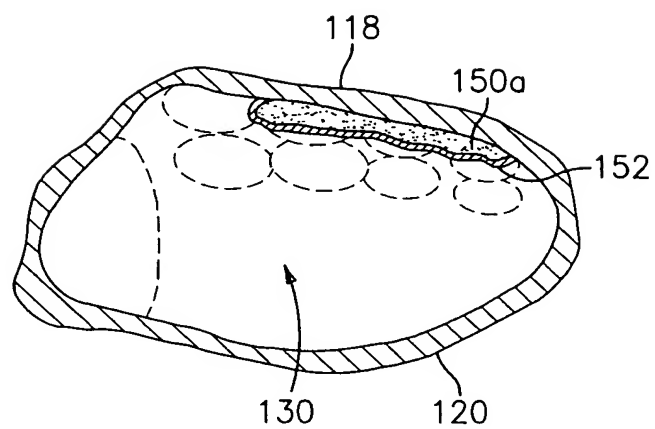

FIG. 14B

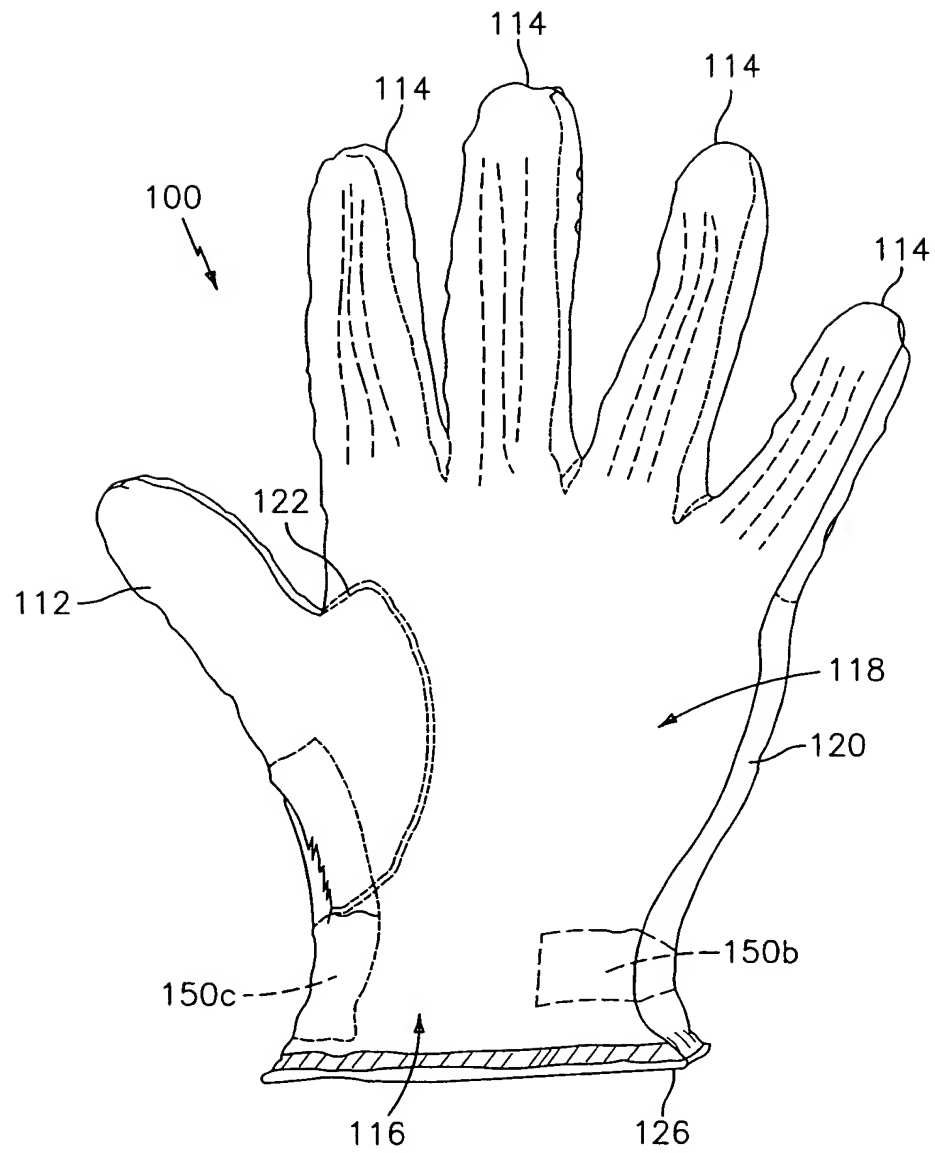

**FIG. 15A**

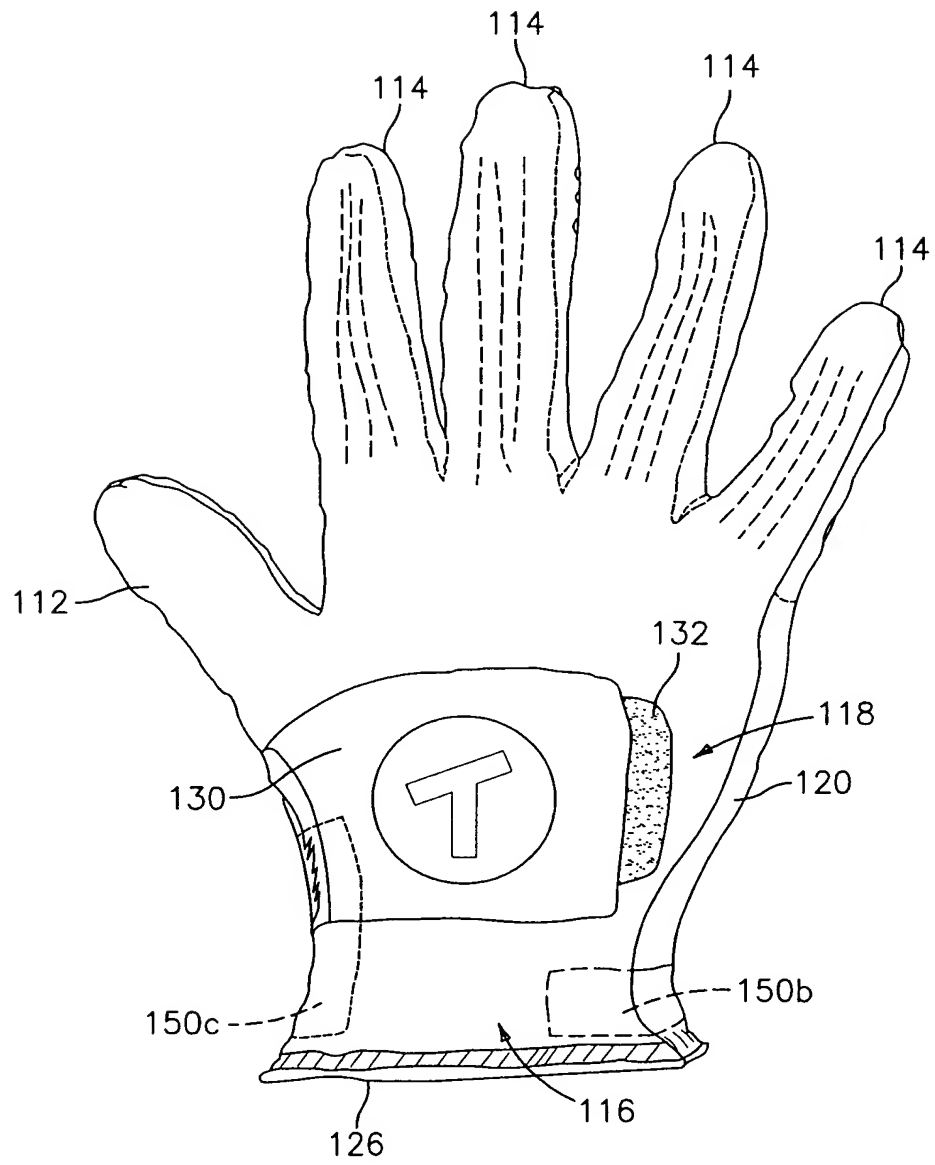

FIG. 15B

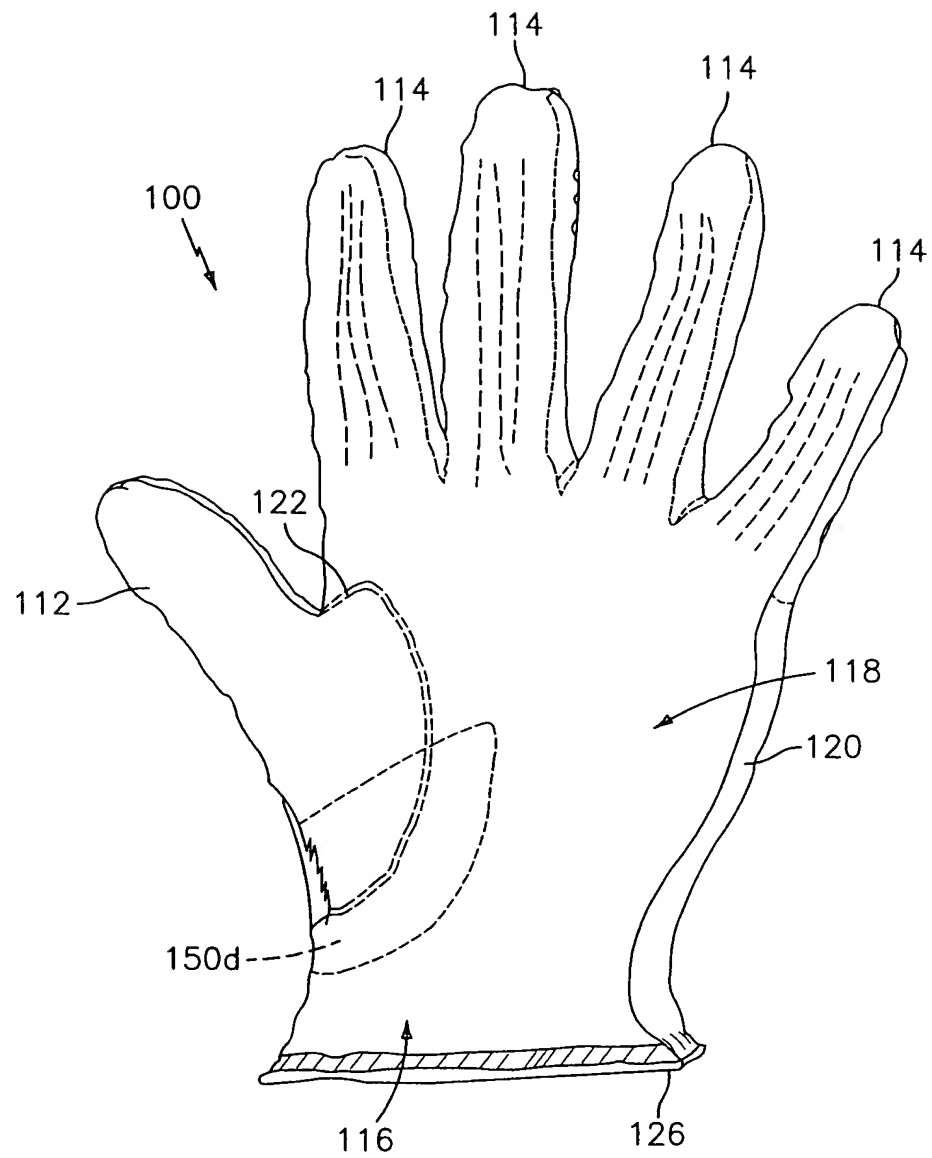

FIG. 16

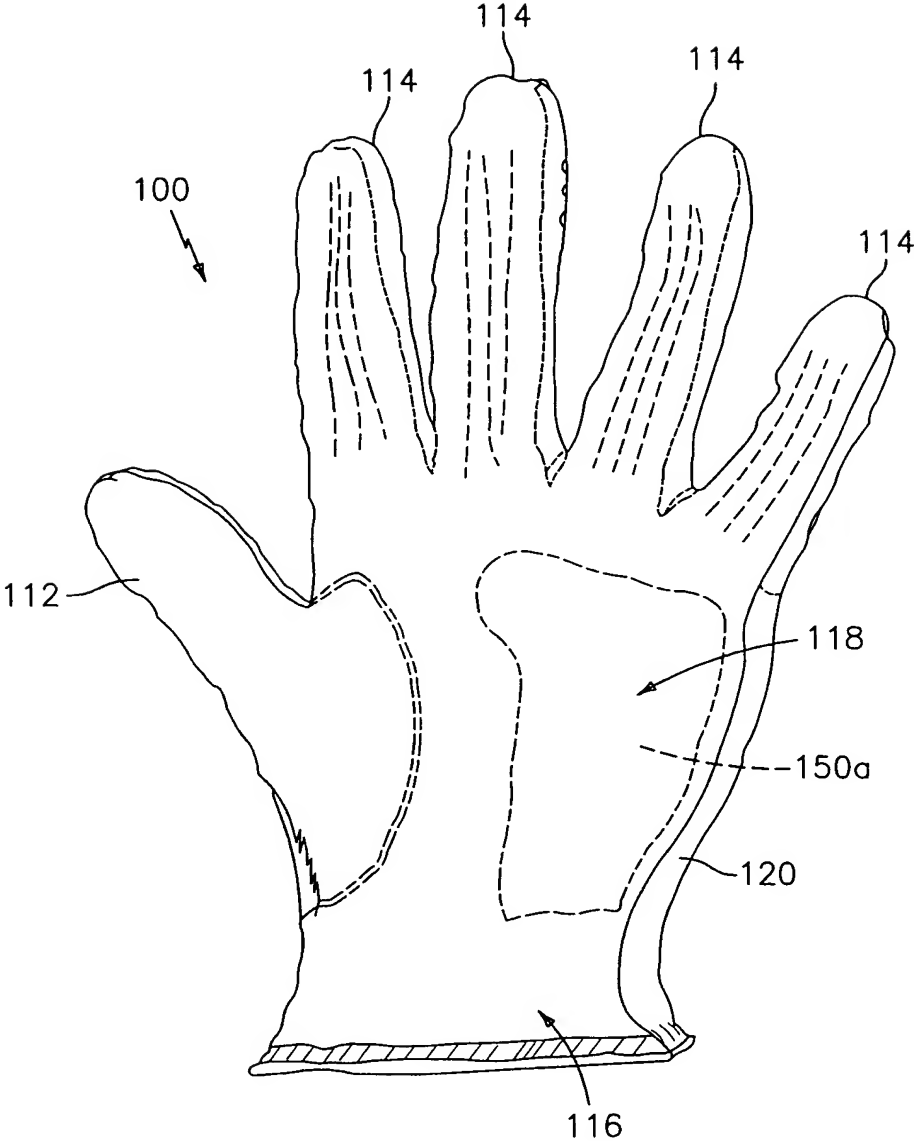

FIG. 17

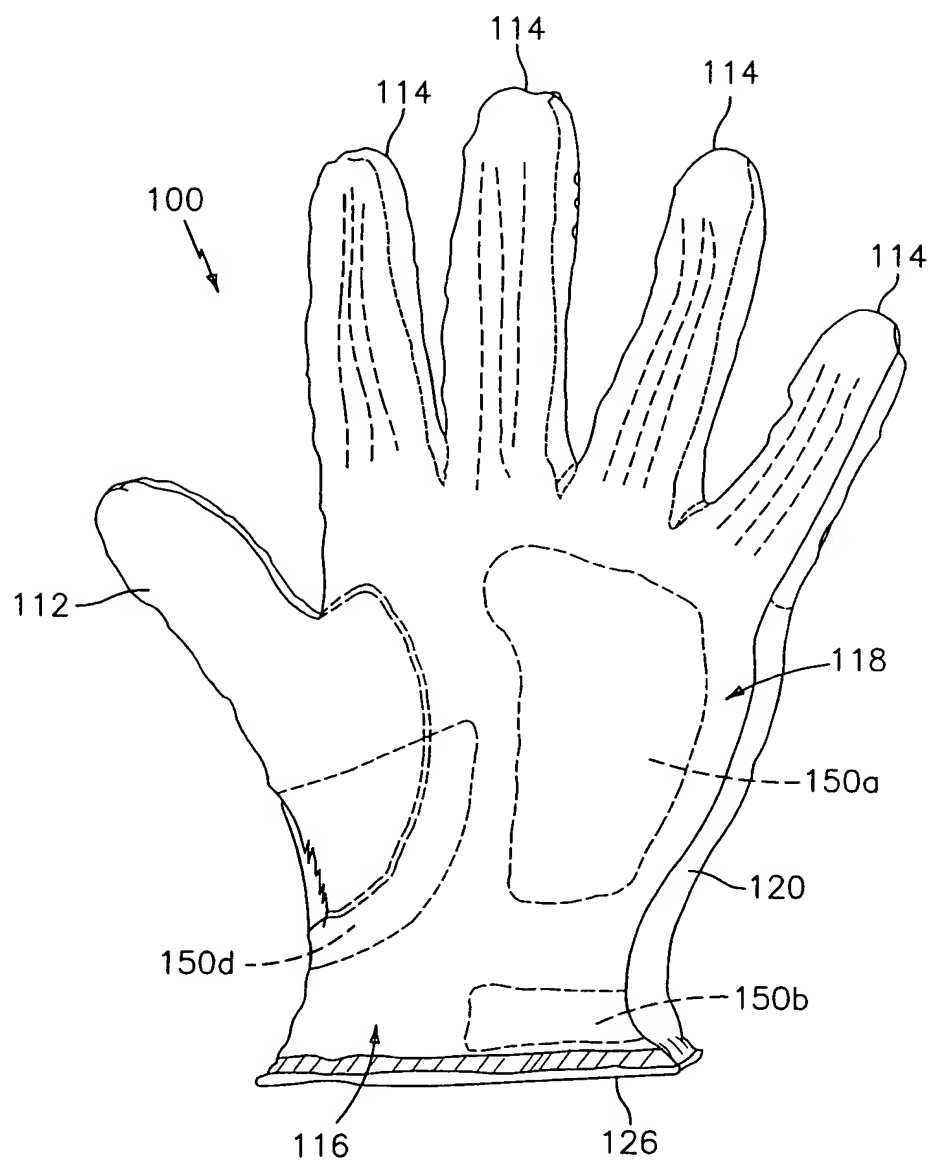

**FIG. 18**

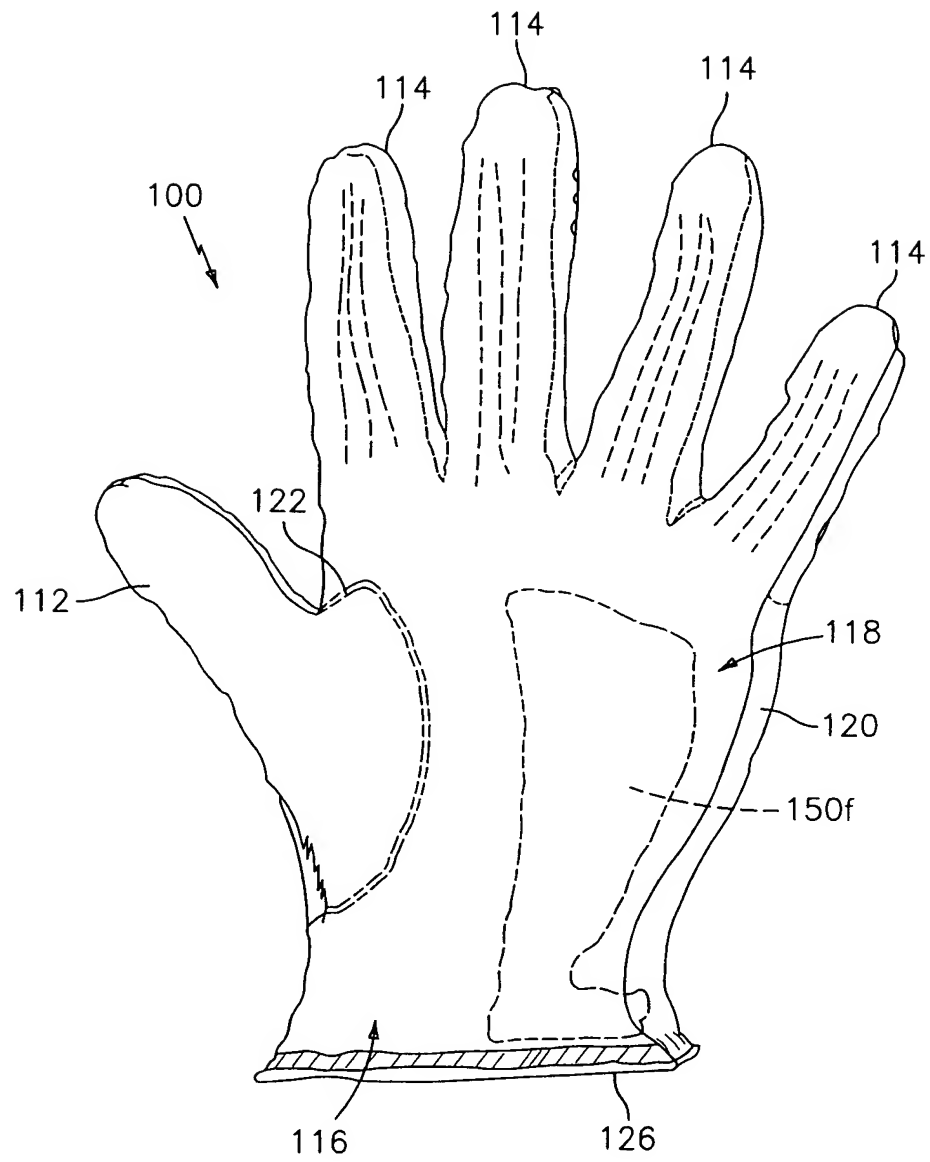

FIG. 19

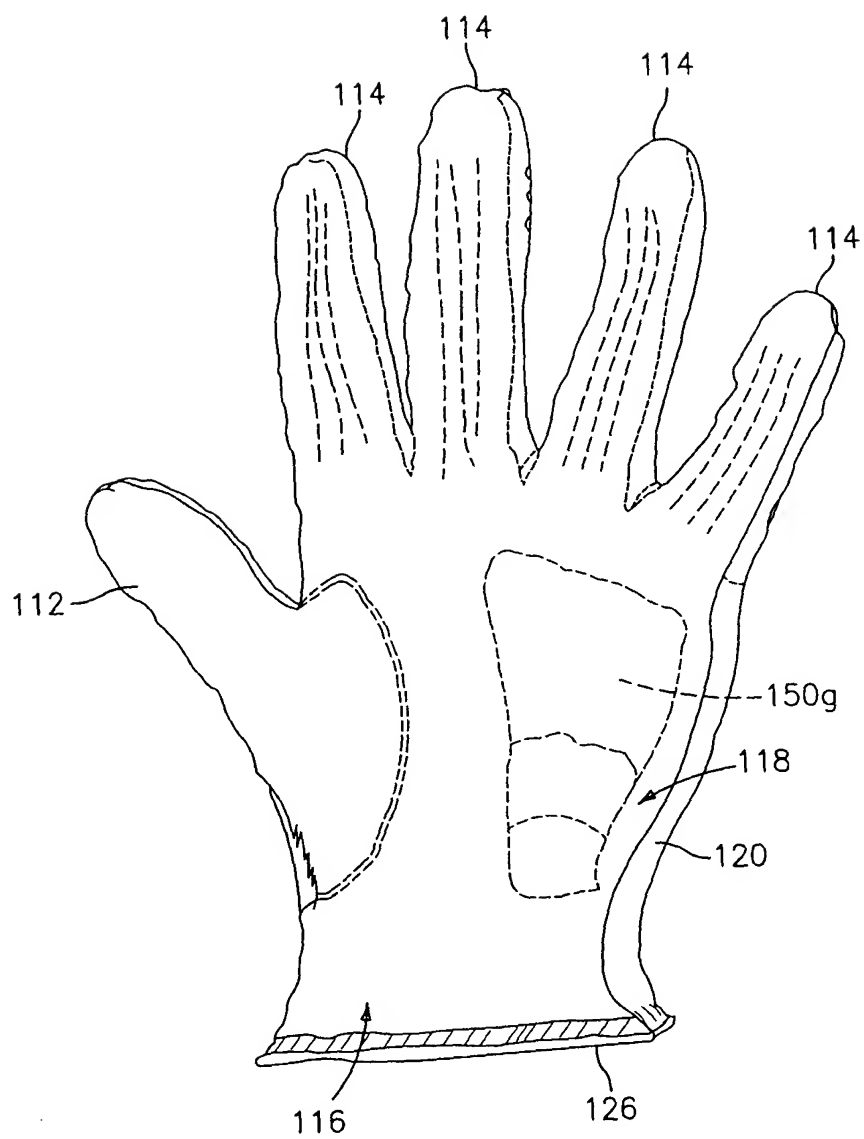

FIG. 20

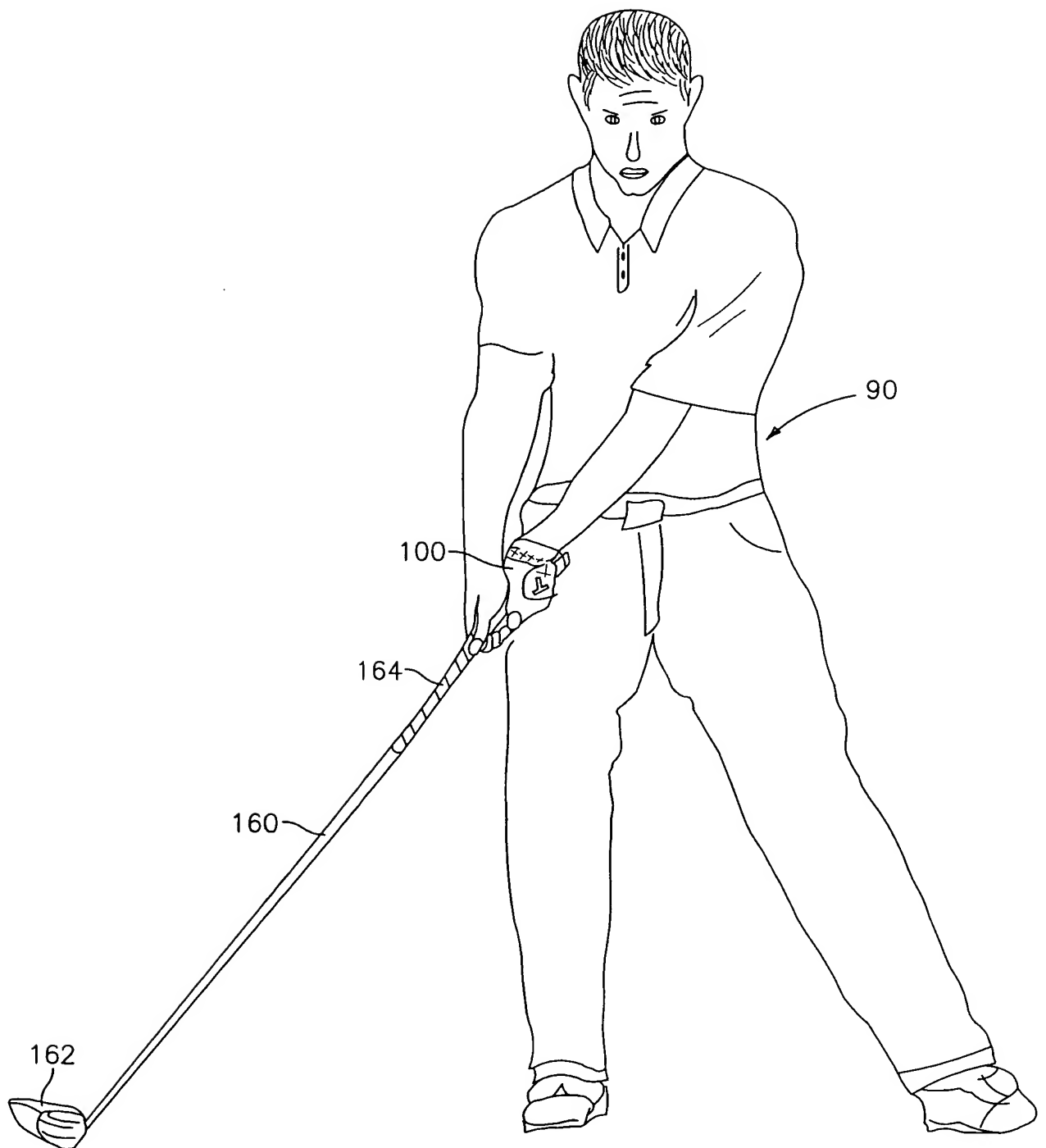

FIG. 21A

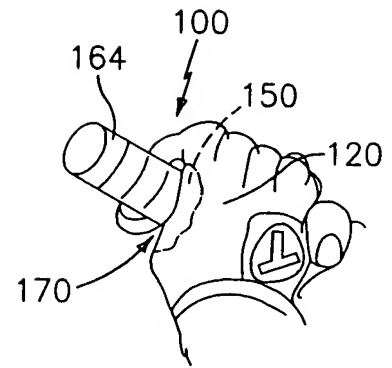

FIG. 21C

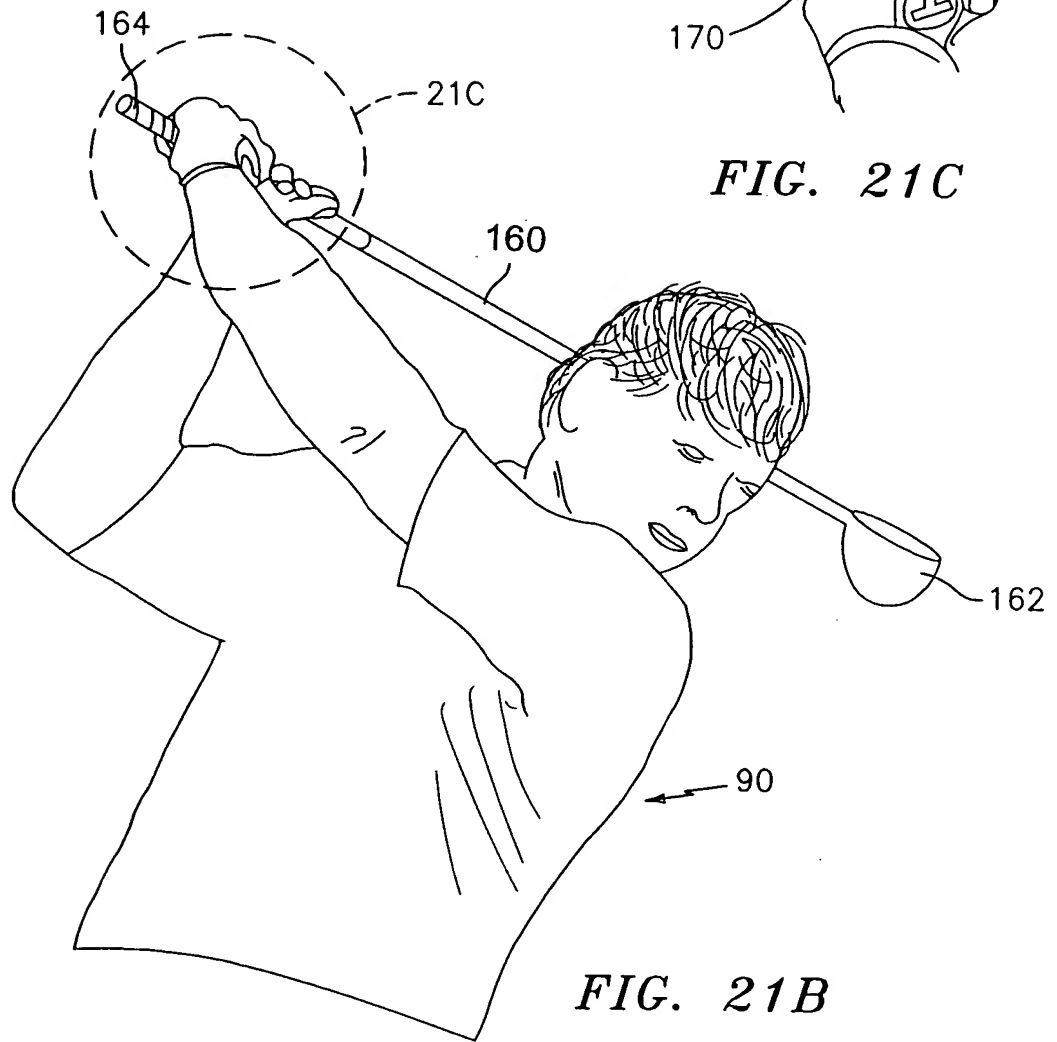

FIG. 21B

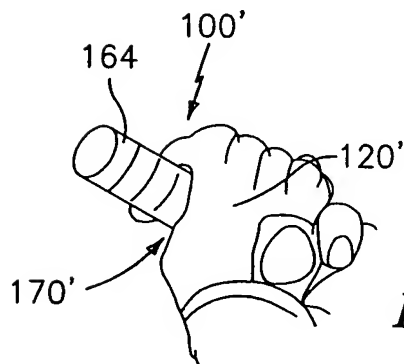

FIG. 21D

FIG. 22